

### PennHIP Report

Referring Veterinarian: Dr Sarah Foust Email: rvvscustomerservice@gmail.com	Clinic Name: River View Veterinary Service Clinic Address: 215 N Main St Port Byron, IL 61275 Phone: (309) 848-9093 Fax: (309) 848-9094
--	---

### Patient Information

Client: VAN MAANEN, MATT Patient Name: PRUITT DU CLAN DES PERDRIX Reg. Name: PRUITT DU CLAN DES PERDRIX PennHIP Num: 142783 Species: Canine Date of Birth: 04 Mar 2019 Sex: Male Date of Study: 03 Jun 2020 Date of Report: 05 Jun 2020	Tattoo Num: Patient ID: 9126 Registration Num: SS17662901 Microchip Num: 250268722004457 Breed: EPAGNEUL BRETON Age: 15 months Weight: 34 lbs/15.4 kgs Date Submitted: 03 Jun 2020
---	---

### Findings

Distraction Index (DI): Right DI = 0.53, Left DI = 0.43. Osteoarthritis (OA): <b>No radiographic evidence of OA for either hip.</b> Cavitation/Other Findings: No cavitation present.
---

### Interpretation

Distraction Index (DI): The laxity ranking is based on the hip with the greater laxity (larger DI). In this case the DI used is 0.53.  
 OA Risk Category: The DI is between 0.50 and 0.69. This patient is at moderate risk for hip OA.  
 Distraction Index Chart:



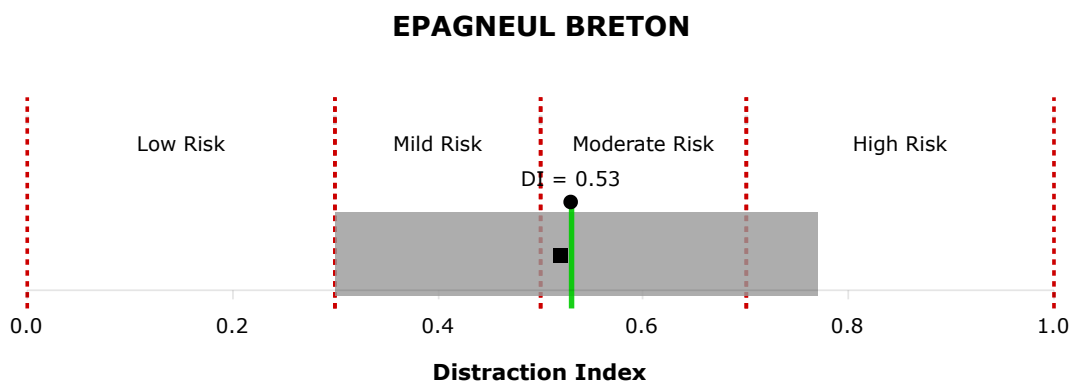

**BREED STATISTICS:** This interpretation is based on a cross-section of 57 canine patients of the EPAGNEUL BRETON breed in the AIS PennHIP database. The gray strip represents the central 90% range of DIs (0.30 - 0.77) for the breed. The breed average DI is 0.52 (solid square). The patient DI is the solid circle (0.53).

**SUMMARY:** The degree of laxity (DI = 0.53) falls within the central 90% range of DIs for the breed. This amount of hip laxity places the hip at a moderate risk to develop hip OA. **No radiographic evidence of OA for either hip.**